# Rehabilitation of endodontically treated tooth with anatomic post and core: a novel approach

Shishir H. Singh<sup>1</sup>, Rajesh S. Podar<sup>2</sup>, Shashank Babel<sup>3</sup>, Swapnil Chandekar<sup>4,\*</sup>, Jinal J. Shah<sup>5</sup>

<sup>1</sup>Dean and HOD, <sup>2</sup>Professor, <sup>3</sup>Senior Lecturer, <sup>4,5</sup>Post Graduate, Dept. of Conservative Dentistry and Endodontics, <sup>1-5</sup>Terna Dental College and Hospital, Navi Mumbai, Maharashtra, India

## \*Corresponding Author: Swapnil Chandekar

Email: swapnilchandekar53@gmail.com

### Abstract

The introduction of fiber posts has a great impact on the clinical procedures on restoring endodontically treated teeth. Endodontically treated teeth with severe coronal destruction have been a very common clinical procedure in the restorative clinical practice. This translucent fiber post is covered by a layer of light cured resin which allows for an individual anatomical modelling of the post through its insertion in root canal with the aim of achieving a better adaptation, retention. In this way, the combination of two restorative materials (compound resin and post) will serve and behave biomechanically as a replacement for the lost dentin structure. The aim of this clinical case report is to exhibit the preparation of anatomical post by using composite resin and fiber-glass posts on upper right central incisor with weakened root, with the objective of reinstate the coronal portion of the tooth.

**Keywords:** Glass fiber post, Anatomic post, Post and core, Adaptation, Retention.

#### Introduction

The introduction of fiber posts has a great impact on the clinical procedures on restoring endodontically treated teeth. There has been continuous research on these products to modify the type of fibers from (carbon to quartz to glass) as well as the shape of the posts. Endodontic treatment of teeth with severe coronal destruction has been a very common clinical procedure in the restorative clinical practice. In these clinical situations, there will be a prominent need for use of intraradicular retainers to obtain greater stability and retention of the restoration to the remaining teeth. 1,2

The restorative technique known as an anatomical post is proposed for the rehabilitation of anterior teeth with extensively compromised root canal and with significant removal of dentin tissue.<sup>3</sup>

This translucent fiber post is covered by a layer of light cured resin which allows for an individual anatomical modeling of the fiber post through its insertion in root canal with the aim of achieving a better adaptation, and retention. In this way, the combination of two restorative materials (compound resin and post) will serve and behave biomechanically as a replacement for the lost dentin structure.<sup>4</sup>

The anatomical posts have an extremely favorable prognosis in cases of fragile roots due to loss of dentin

structure and they contribute significantly to the rehabilitation of the tooth both in the aspect of the masticatory function and in aesthetics.<sup>5</sup>

In addition, the glass fiber posts have a more uniform distribution of tension in the occlusal and radicular region when compared with metal posts.<sup>6</sup>

The aim of this clinical case report is to exhibit the preparation of anatomical post by using composite resin and fiber-glass posts on upper right central incisor with weakened root, with the objective of reinstate the coronal portion of the tooth.

## Case Report

An eighteen-year-old male patient reported to Department of Conservative Dentistry and Endodontics, Terna Dental College & Hospital with chief complain of fractured tooth in upper anterior tooth region.

On complete clinical examination patient presented with

- Complicated crown fracture with upper right central incisor and mesial mobile segment with no pain on percussion test.
- 2. On pulp vitality test there was no response to cold and electric pulp test.

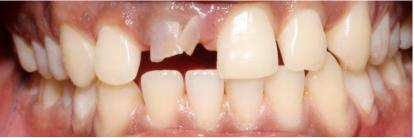

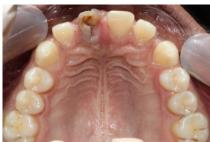

Fig. 1&2: Initial labial aspect, Initial palatal aspect

Prognosis of endodontic treatment and anatomical post was proposed to the patient, in order to recover the function and aesthetics of the tooth and provide for future rehabilitation of the tooth with a full ceramic crown.

Under all aseptic conditions anterior superior alveolar nerve block (ASA) & incisive nerve block was injected. The mesial mobile segment was extracted and complete caries excavation was done followed by endodontic procedure with the aim of satisfactory Endodontic treatment.

With the aim of coronal dentin conservation, access opening was done with safe end tapered fissure carbide bur (ESE-018). Working length determination was done with apex locator (ProPex Pixi, Dentsply Sirona & Maillefer) and radiographic method (22mm). Root canal preparation was done by K-hand files (Mani, Inc, Japan) by step back technique up to size #120. Desired master cone (70/2) was evaluated prior to obturation, and obturation was done by cold lateral compaction technique.

After endodontic treatment post space preparation was done with largo burs size # 1,2 up to 18 mm of canal working length.

After the post space preparation desired fiber post was selected #2 (Medicept, Self- post, glass fiber post) And layering on fiber post was done in increments with packable composite resin, in order to replicate the anatomic from of root canal with photo activation (curing cycle of 20 sec for each increment). The anatomic post was then gently pulled out of the canal and additional light curing of 20 sec was performed inorder to completely polymerize relining resin.

Clinically the coronal tooth structure was compromised so in order to achieve final tooth restoration with sound tooth margins, clinical crown lengthening procedure was carried out in Dept. of Periodontics & implantology Terna Dental College & Hospital.

On periodontal examination inadequate crown height and 1mm of gingival sulcus depth was with upper right central incisor and on transgingival probing the depth was 2mm. Hence, osseous reduction was done to maintain the biologic width.

Under local anesthesia with adrenaline 1:80000 bleeding points were marked at 2mm from gingival margin. External bevel incision followed by cerivicular incision was taken and 2mm of gingival tissue was excised.

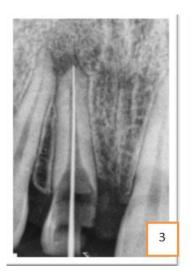

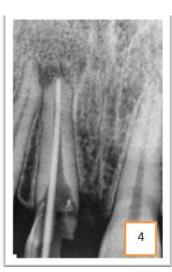

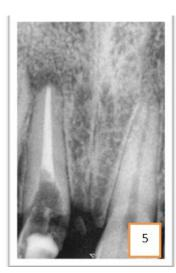

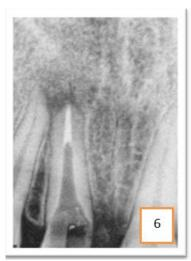

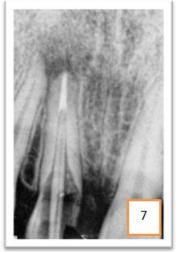

Fig. 3-7: Working length # 21mm, Master cone, Obturation, Post space preparation, Post fit

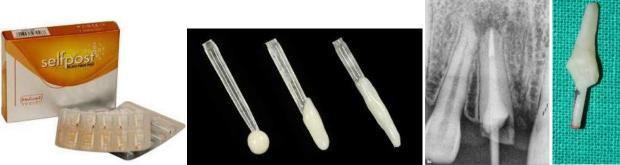

Fig. 8: Radiographic and clinical appearance of anatomic post

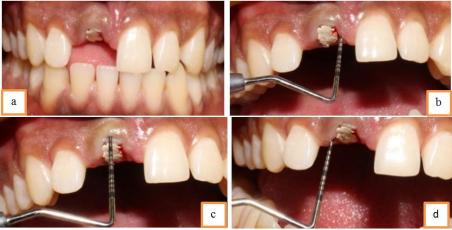

Fig. 9: (a-d showing pre-operative required length for CLP)

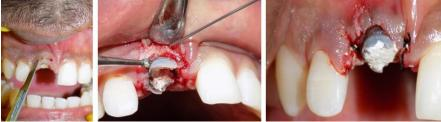

Fig. 10: Clinical crown lengthening procedure

Flap was raised and 3mm osseous reduction was done followed by placement of interdental sutures, and COE pack.

After one week patient was recalled for suture removal and for core build up. Maxcem Elite self-etch, self-adhesive resin cement (kerr) was mixed according to manufacturer instructions and dispensed and luted over the anatomic post. Excess cement was removed and photo activation of anatomic post was done for (20 sec).

After the luting of post, coronal reconstruction was done with the same composite resin in incremental portions and followed by photo activation of each increment for (20 sec).

To complete the restorative manifesto, the prosthetic preparation of the core was done for future execution of a full ceramic crown with diamond burs. Addition silicon impression was made (DMG silagum, Hamburg, Germany) for the prepared tooth surface and irreversible hydrocolloid impression was made for lower arch

The impressions were poured using type IV die stone, and the casts were mounted on a semi-adjustable articulator. Patient was recalled for the next appointment after 3 days. The All ceramic crown was evaluated intraorally to assess marginal fit and esthetics before definitive cementation procedures. The resin cement (Maxcem Elite, self-etch, self-adhesive resin cement, kerr) was applied on the cementation surface of crown, the crown was then placed on the desired tooth, by paying attention to achieve full seating using finger pressure. Further a thin explorer was used to remove excess luting material extruded from the crown margins and then photo activation of all ceramic crown was done for (40 sec) on the labial as well as the palatal aspect.

Diamond burs and polishing discs were used to reduce high points, followed by interproximal flossing. Static and dynamic occlusions were checked. The patient was recalled after 3 weeks for re-checking for occlusion, proximal contact relationships, marginal integrity, and gingival marginal health.

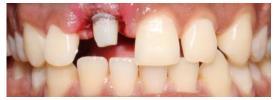

Fig. 11: Prosthetic preparation of the core

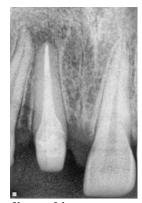

Fig. 12: Final radiographic appearance glass fiber post and core

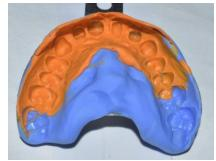

Fig. 13: Addition silicon Impression

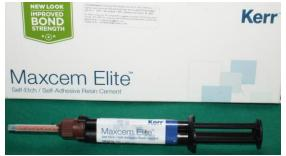

Fig. 14: Maxcem Elite self-etch, self-adhesive resin cement (kerr)

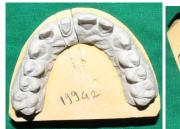

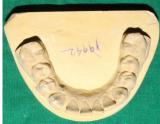

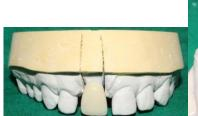



Fig. 15,16: Final master cast with crown prosthesis, Cementation of crown prosthesis

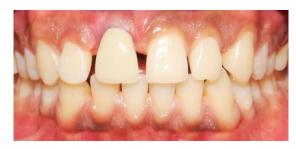

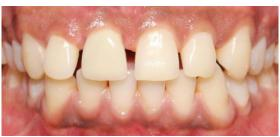

Fig. 17-18: Post-operative view, one year follow up

## Discussion

Teeth submitted to endodontic treatment typically have extensive loss of dental structure and requires the use of intraradicular retainers and filling cores to hold the final restoration.<sup>7</sup>

Cast-metal cores can be made to adapt well to the remaining root structure, they can produce a wedging action under masticatory forces, resulting in root fractures and condemning the tooth to extraction.<sup>8</sup>

Prefabricated fiber posts do not resemble the individual root canal anatomy and adapt inaccurately, thereby obliging the operator to employ excessive amounts of resin cement to replace lost structure. Several techniques have been suggested to restore weakened root canals, amongst them is the technique of anatomical shaping of prefabricated fiber posts with a composite resin into the root canal. This technique provides a close adaptation of the post to the root

canal, reduces the resin cement thickness, improves the mechanical and retentive properties of restored teeth and significantly reduces the chance of root fracture.<sup>11</sup>

The present case was suitable for the preparation of a direct anatomic post. The tooth had a flared root canal with thin radicular dentin. Introducing a conventional fiber post into the canal required a thick layer of luting cement to fill up the spaces between the loosely fitting post and the canal walls. This would have subjected the restoration and tooth to adhesive failure and/or post debonding. Thus, using a post well-fitted to the canal shape allows the use of a thin, uniform layer of cement that increases retention.

In the direct anatomical post technique, as performed in this case report, the fiber post is relined in the root canal, replacing the resin cement with composite resin. This gives it better mechanical and physical properties. This technique is relatively easy; with only a few additional steps beyond those needed to lute a conventional fiber post. <sup>13</sup>

The good performance of the anatomical post techniques in laboratory studies can be attributed to the high hydraulic pressure they put on the cement against the dentin walls, resulting in better contact between the cement/post set and the dentin. This pressure reduces blister formation in the cement, eliminating sources of flaw-initiating sites; increases the number of tubules filled with the resin cement because of better penetration of resin into demineralized dentin and results in a more uniform hybrid layer, with greater resin tags and adhesive lateral branches.<sup>14</sup>

### Conclusion

The anatomical post constituted a clinical alternative for coronal and radicular reconstruction on endodontically treated teeth with significant destruction of dentin tissue. In addition to rehabilitating the tooth, this clinical proposal promotes a more balanced distribution of tensions from mastication without compromising the remaining tooth, minimizing the risks of radicular fracture.

One of the most important factors that this restorative alternative provides is the possibility for an aesthetic result with the use of a metal-free full crown.

## Conflict of Interest: None.

#### References

 Torabi K, Fathahi F. Fracture of endodontically treated teeth restored by different FRC posts: An in vitro study. *Indian J Dent Res* 2009;20:282-287.

- Hattori M, Takemoto S, Yoshinari M, Kawada E, Oda Y. Durability of fiber-post and resin core build-up systems. *Dent Mater J* 2010;29(2):224-228.
- Clavijo VG, Reis JM, Kabbach W, Faria e Silva AL, Oliveira Junior OB, & Andrade MF Fracture strength of flared bovine roots restored with different intraradicular posts. *J Appl Oral* Sci 2009;17(6)574-578.
- Zicari F, Couthino E, De Munck J, Poitevin A, Scotti R, Naert I et al. Bonding effectiveness and sealing ability of fiber-post bonding, *Dent Mater* 2008;24(7)967-977.
- Perdiga o J, Gomes G, & Augusto V The effect of dowel space on the bond strengths of fiber posts. J Prosthodont 2007;16(3):154-164
- Grandini S, Sapio S, & Simonetti M Use of anatomic post and core for reconstructing an endodontically treated tooth: A case report. *J Adhesive Dent* 2003;5(3):243-247
- Heydecke G, Butz F, & Strub JR Fracture strength and survival rate of endodontically treated maxillary incisors with approximal cavities after restoration with different post and core systems: An in-vitro study. J Dent 2001;29(6):427-433
- Faria-e-Silva AL, Pedrosa-Filho Cde F, Menezes Mde S, Silveira DM, & Martins LR Effect of relining on fiber post retention to root canal. *J Appl Oral Sci* 2009;17(6):600-604.
- Gomes GM, Rezende EC, Gomes OM, Gomes JC, Loguercio AD, & Reis A. Influence of the resin cement thickness on bond strength and gap formation of fiber posts bonded to root dentin Journal of Adhesive Dentistry 2014;16(1) 71-78.
- Bonfante G, Kaizer OB, Pegoraro LF, & do Valle AL. Fracture strength of teeth with flared root canals restored with glass fibre posts. *Int Dent J* 2007;57(3):153-160.
- Gonc alves LA, Vansan LP, Paulino SM, & Sousa Neto MD. Fracture resistance of weakened roots restored with a transilluminating post and adhesive restorative materials. *J Prosthetic Dent* 2006;96(5) 339-344.
- Yoldas O, & Alac, am T (2005) Microhardness of composites in simulated root canals cured with light transmitting posts and glass-fiber reinforced composite posts. *J Endod* 2005;31(2):104-106
- Zogheib LV, Pereira JR, do Valle AL, de Oliveira JA, & Pegoraro LF Fracture resistance of weakened roots restored with composite resin and glass fiber post. *Braz Dent J* 2008;19(4):329-333.
- Grandini S, Goracci C, Monticelli F, Borracchini A, & Ferrari M (2005) SEM evaluation of the cement layer thickness after luting two different posts. J Adhesive Dent 2005;7(3):235-240.

**How to cite this article:** Singh SH, Podar RS, Babel S, Chandekar S, Shah JJ, Rehabilitation of endodontically treated tooth with anatomic post and core: a novel approach. *Indian J Conserv Endod* 2019;4(1):30-34